



MP Debray

Femme, 33 ans

Dyspnée d'effort

ATCD familial de pneumopathie interstitielle











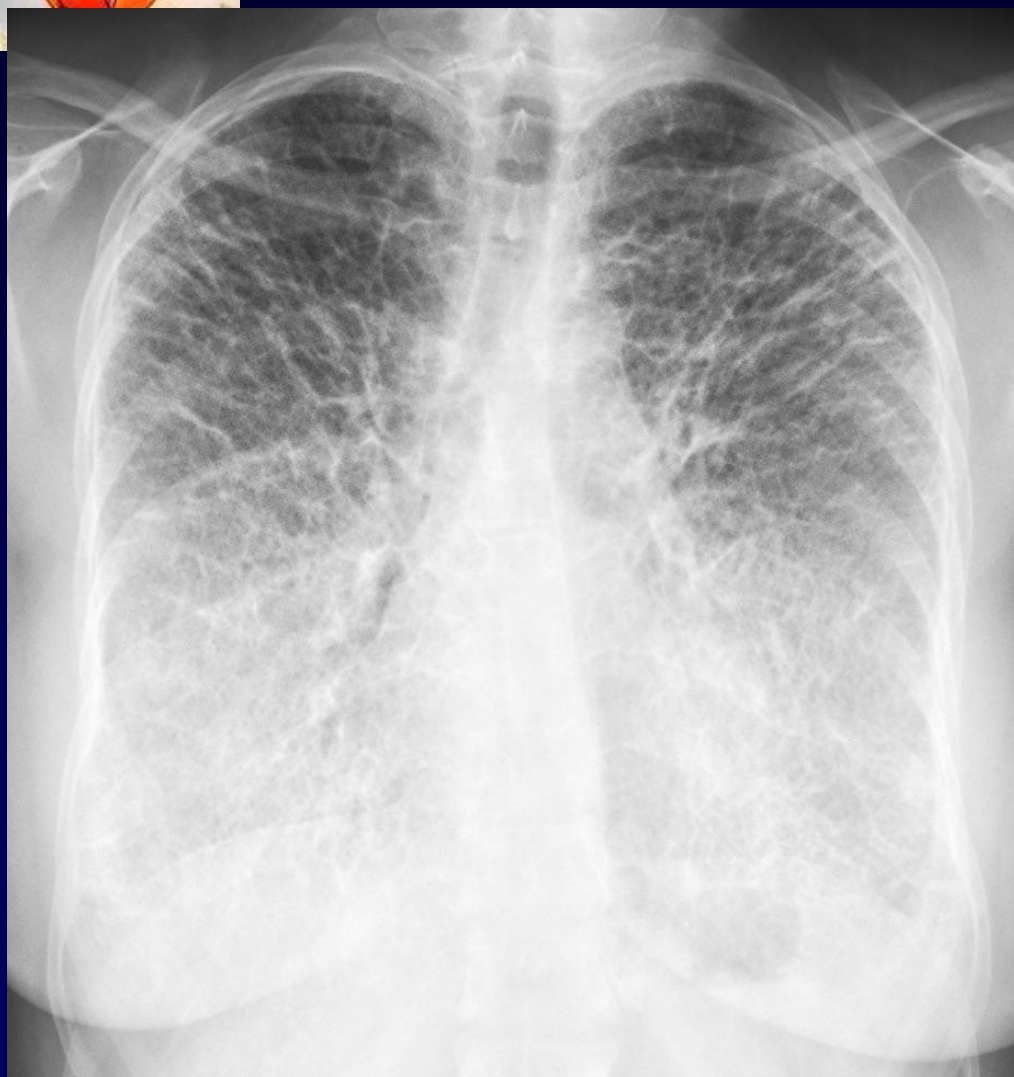

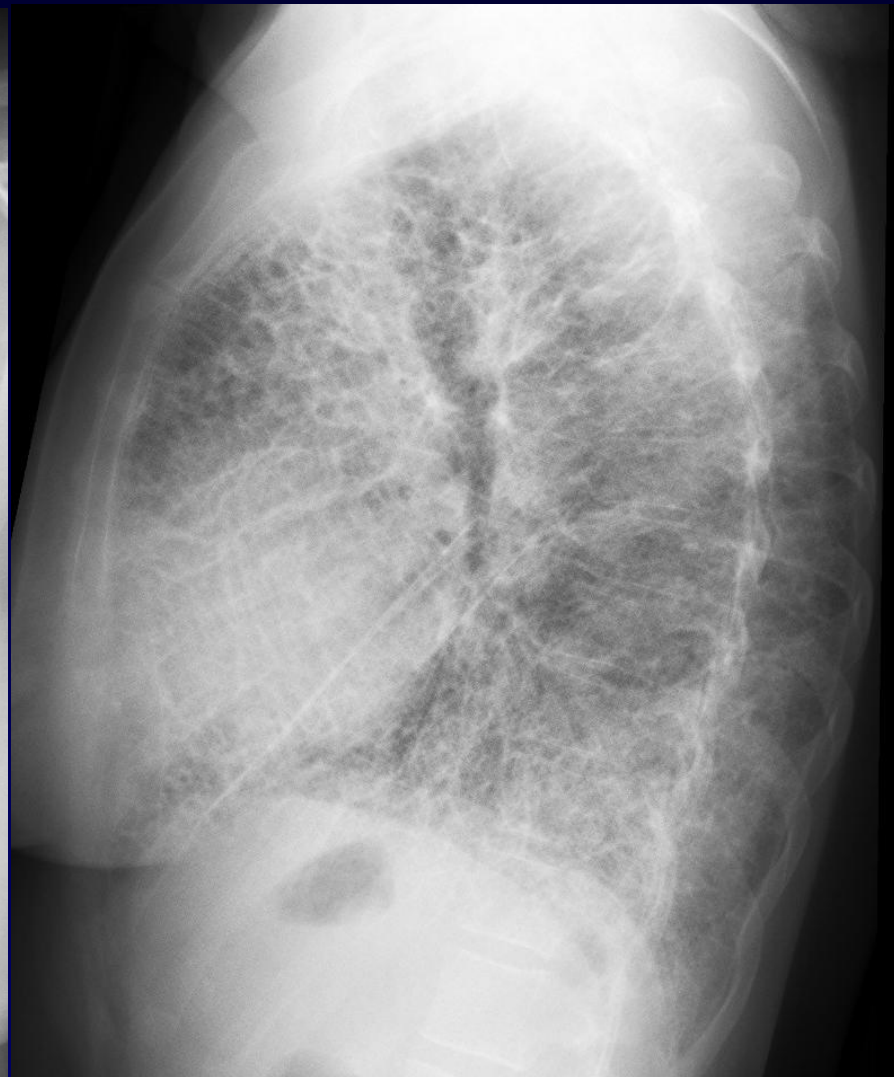

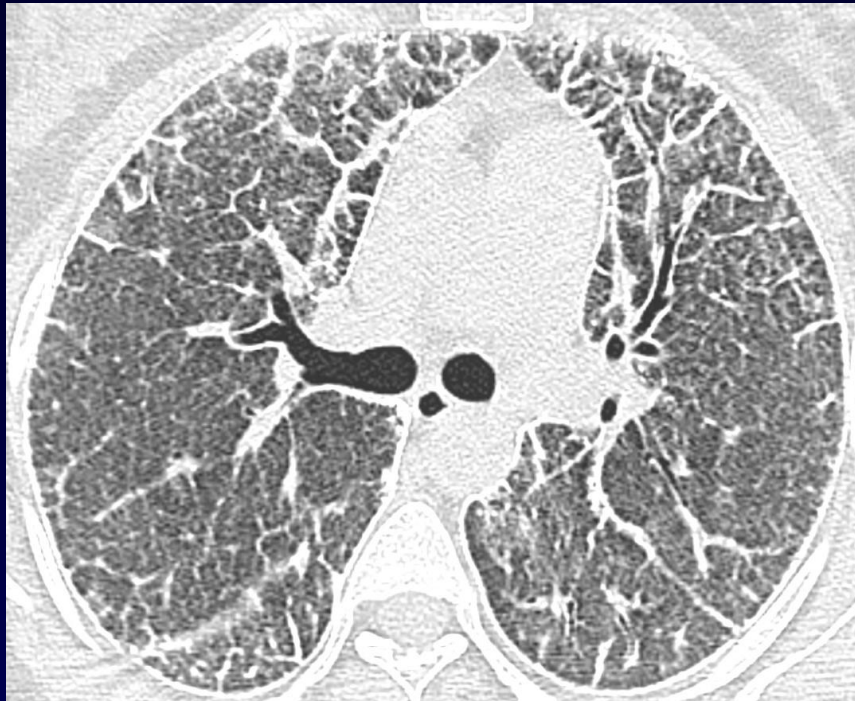

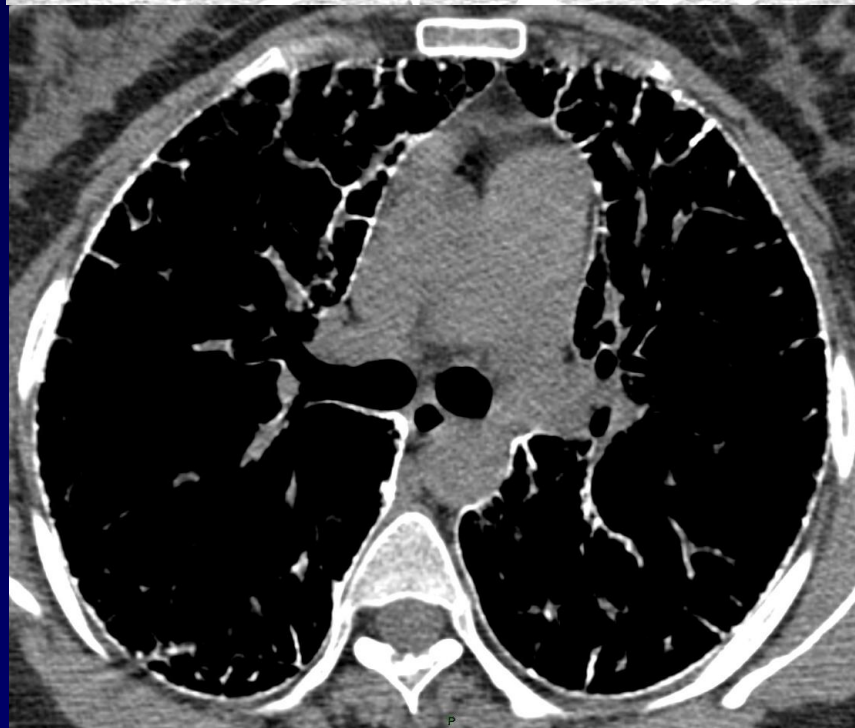

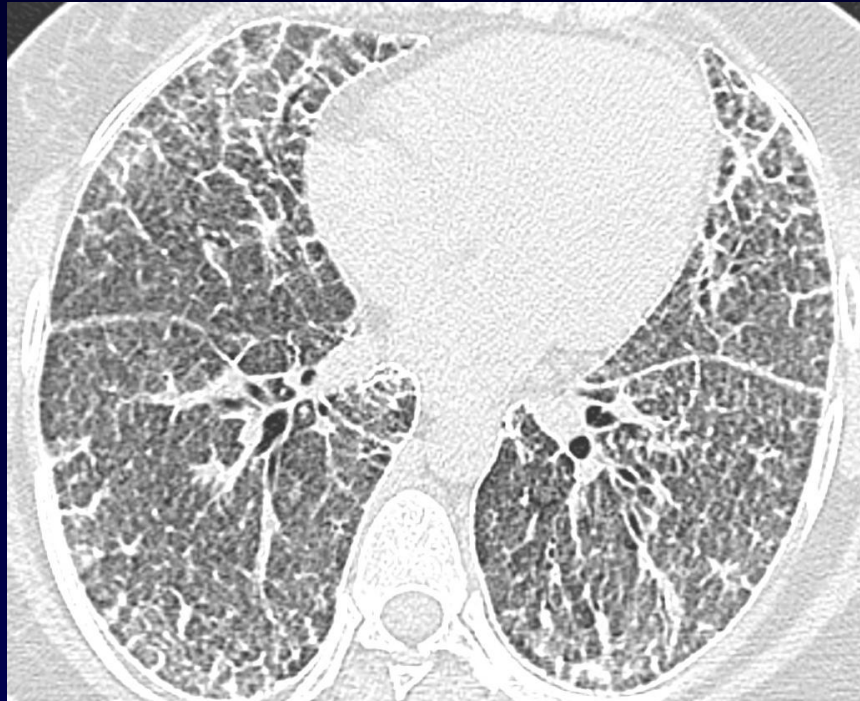

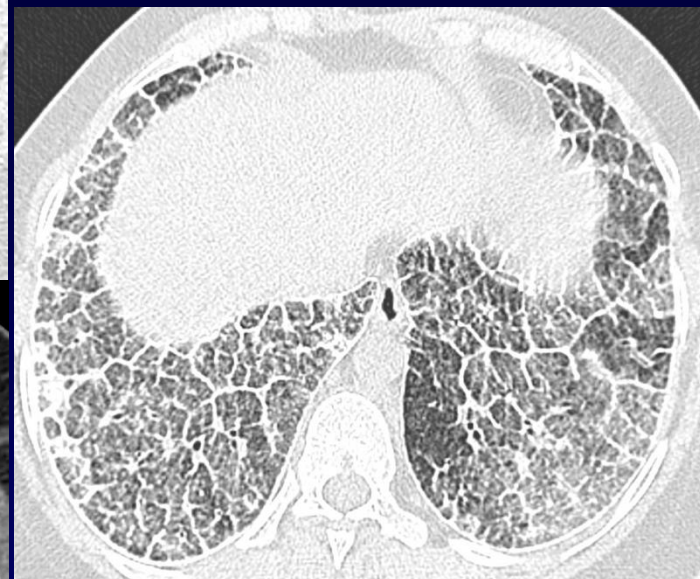

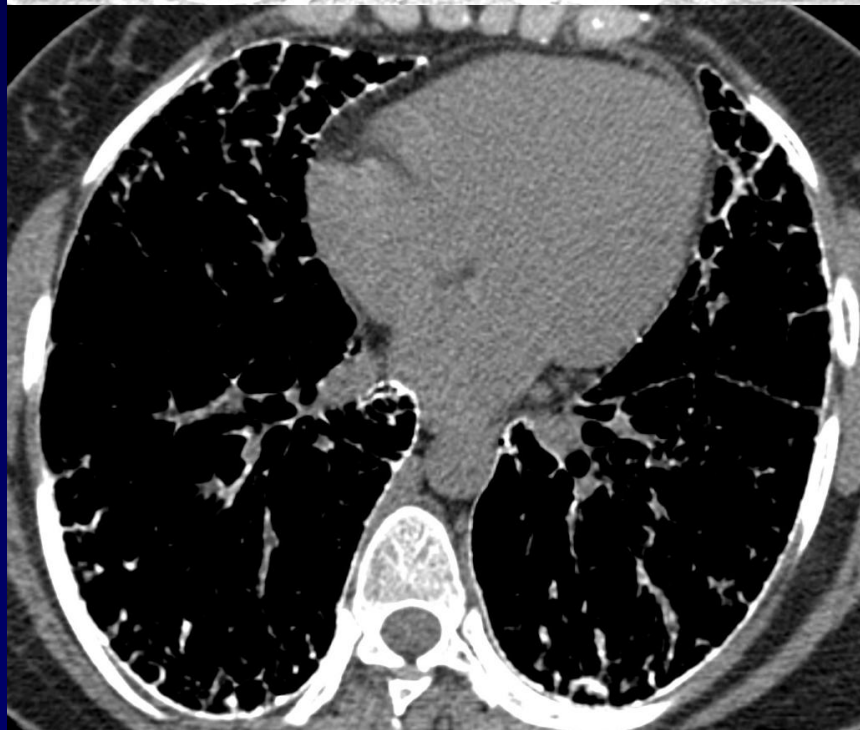

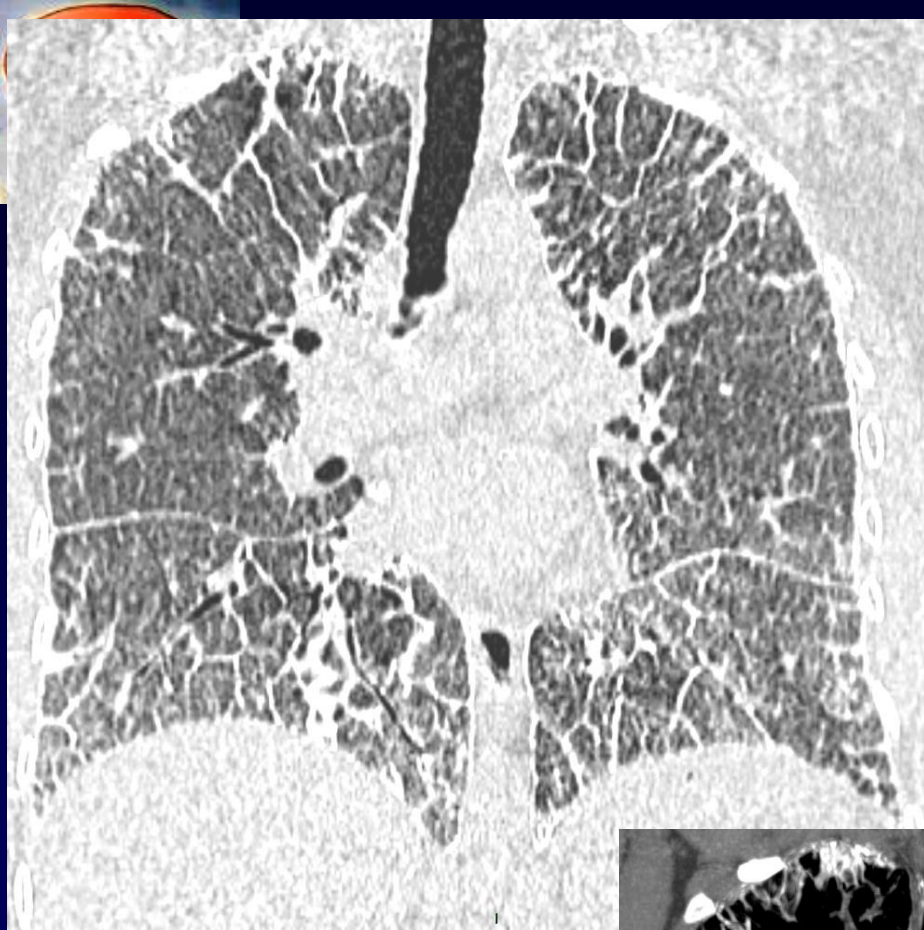

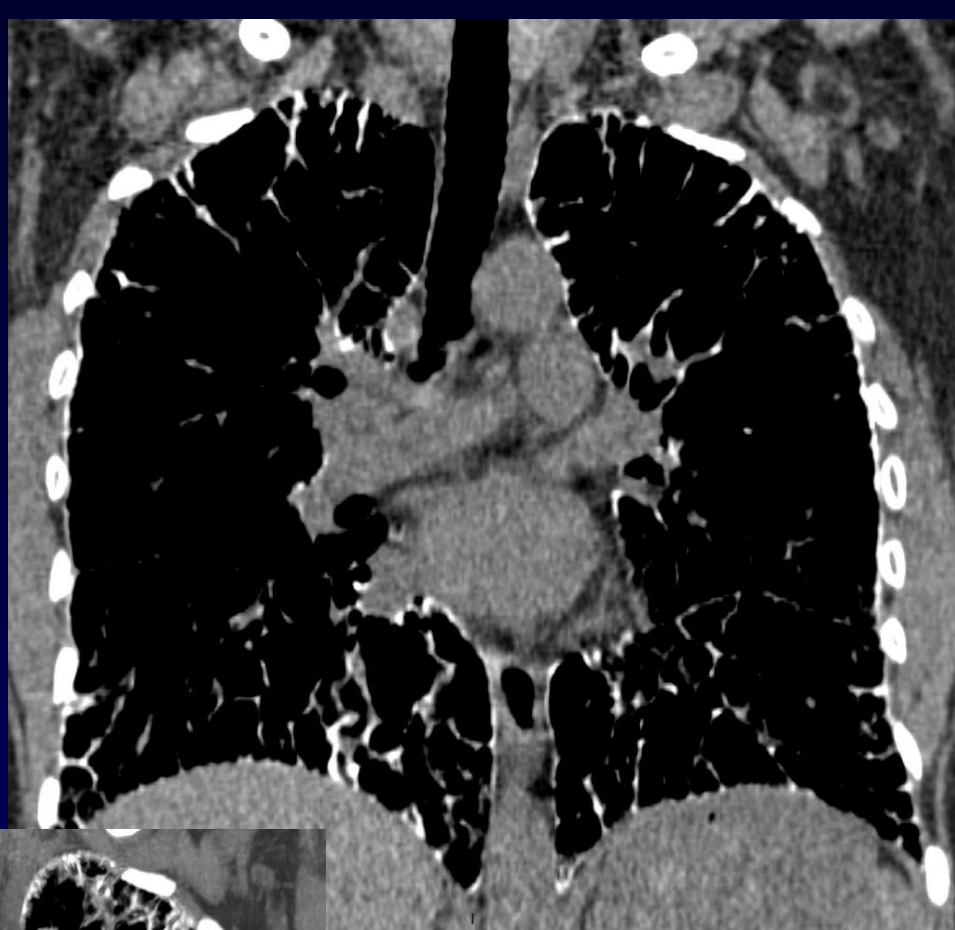

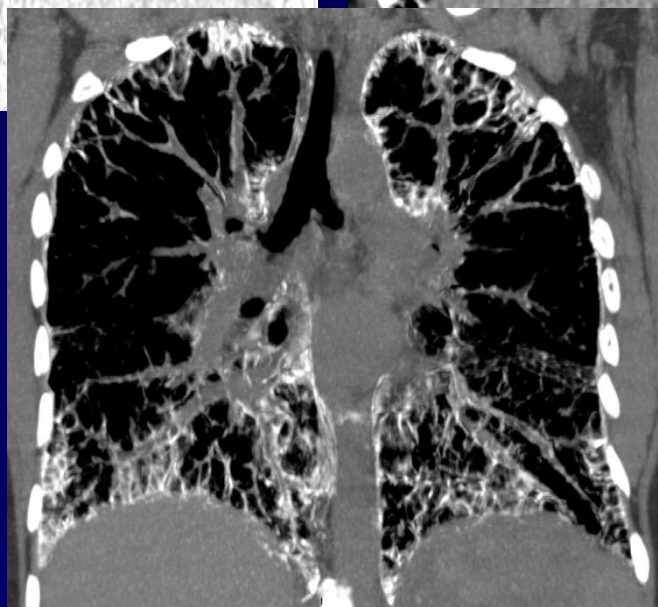

Diagnostic ?



Diagnostic

Microlithiase alvéolaire